Dental History

- *Most recent dental exam:*
1-Aug-1994
- *Most recent dental treatment:*
16-Feb-1994
- *Most recent dental X-Ray:*
31-Jan-1994
- *Teeth are cleaned:*
6 mo.
- *Significant event:*
Check-up

Retracted MIP

Fig. 14

NEW SHEET

Diagnostic Opinion: PERIODONTAL

Full-Mouth Radiographs

Fig. 15

NEW SHEET

Diagnostic Opinion: PERIODONTAL



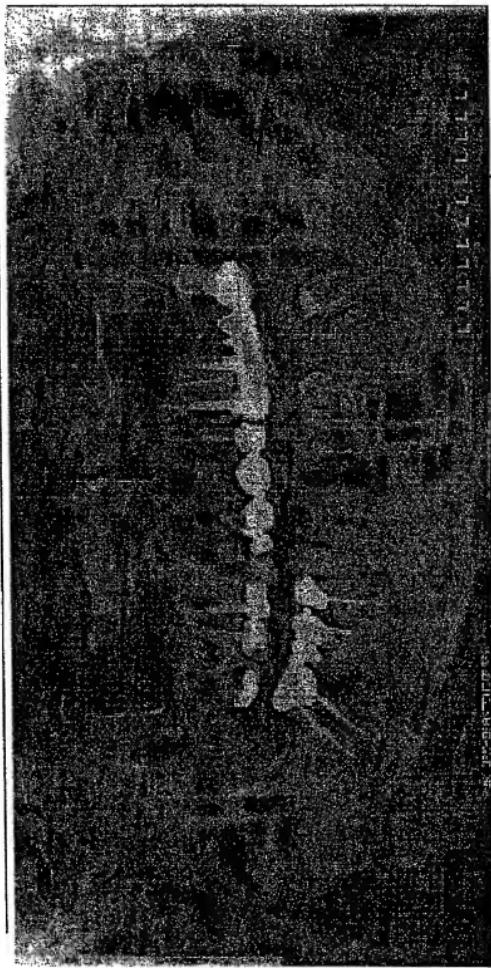

Panoramic Radiograph

246

Fig. 16

NEW SHEET

Diagnostic Opinion: PERIODONTAL

Gingivitis (AAP1) Mild (AAPII) Moderate (AAPIII) Severe (AAPV)

Modified by:

Attachment Loss / Chronic Periodontitis (bone loss):

Site Specific Bone Loss:

Horizontal Bone Loss: 2-15, 18-31

Aggressive Periodontitis:

Secondary Occlusal Traumatism: 

Apical Root Resorption:

Abrasion:

Recession:

Fig. 17

NEW SHEET

Diagnostic Opinion: PERIODONTAL

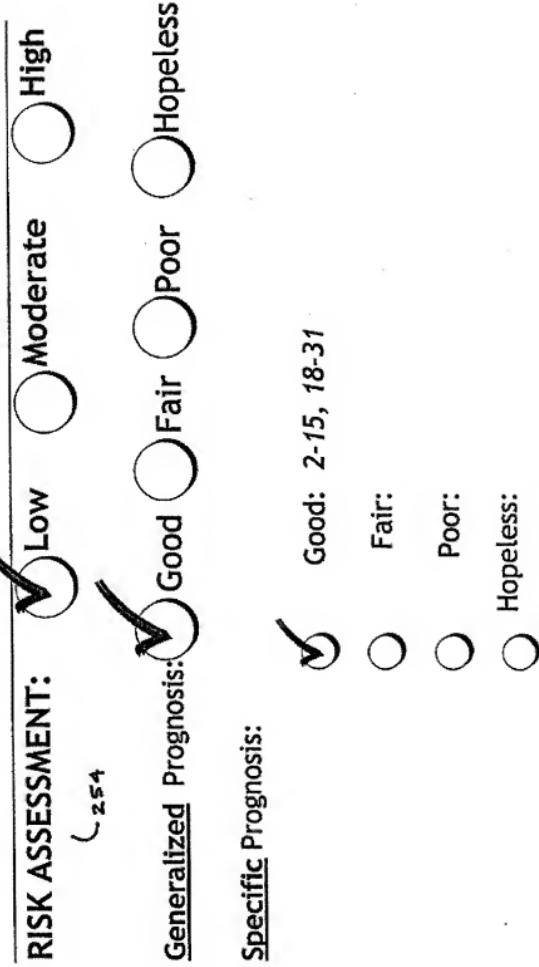

Fig. 18

NEW SHEET

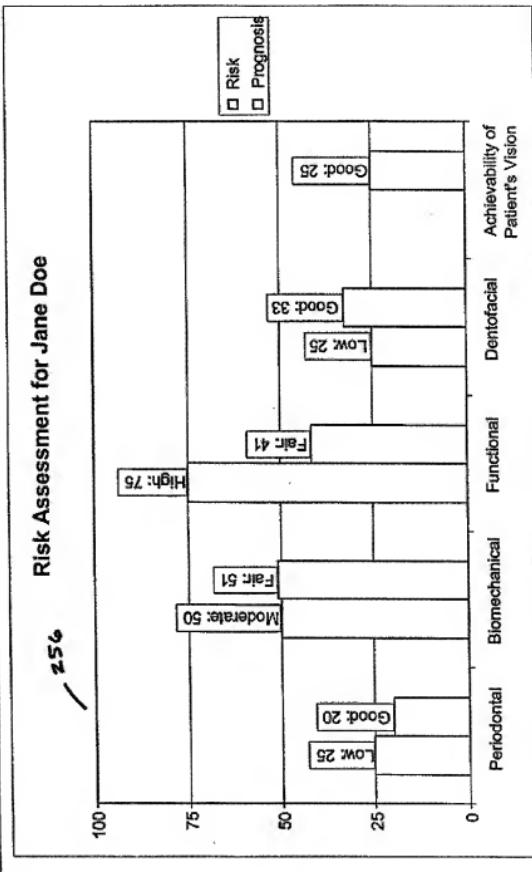

Fig. 19